OPHTHALMIC ARTERY



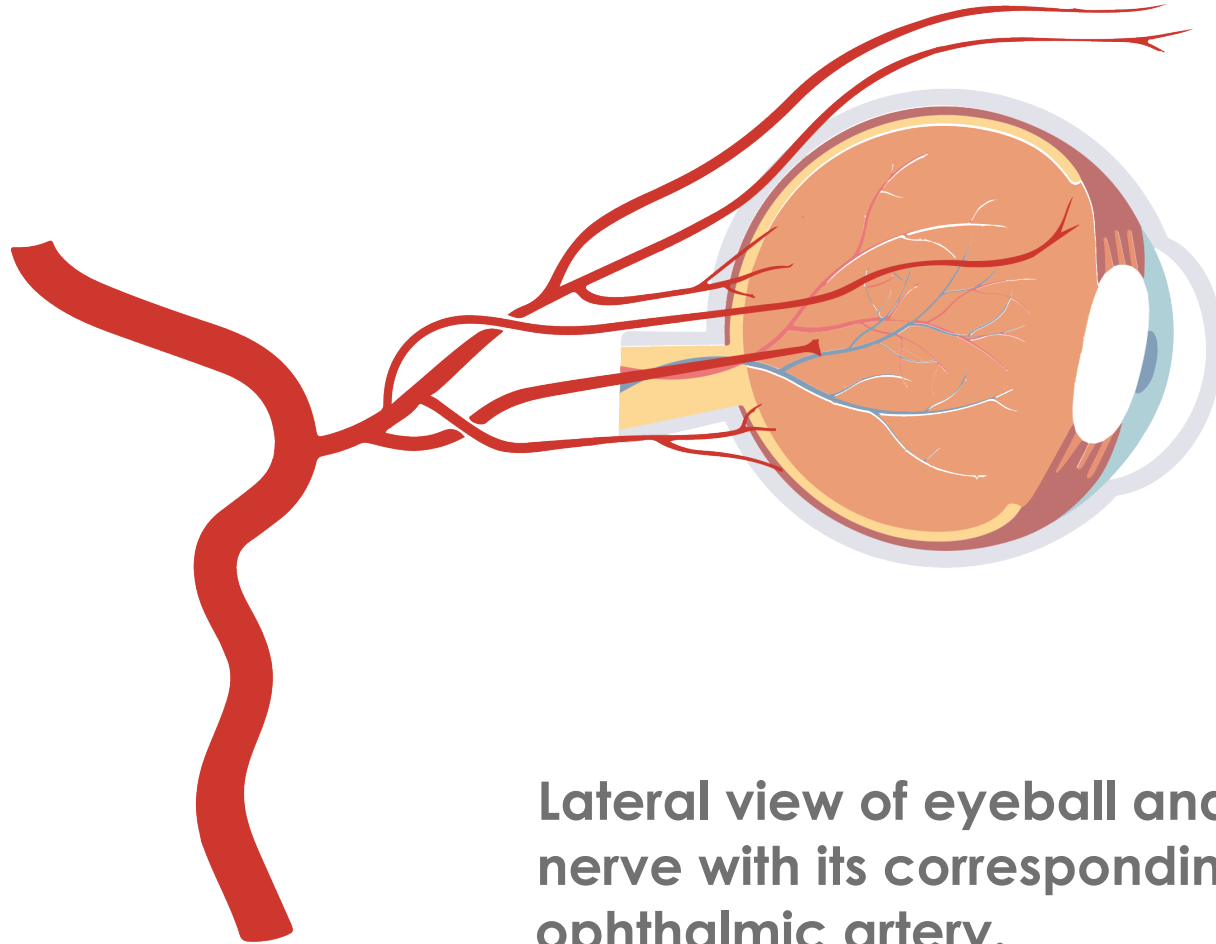

Lateral view of eyeball and optic nerve with its corresponding ophthalmic artery.